"Deciphering The Enigma Of Nasal & Paranasal Anatomy Through Computed Tomography (CT) Imaging"

Dr. Vipin Kumar Bakshi

Associate Professor, Department Of Radio-Diagnosis, Dr. S. S. Tantia M.C.H & R.C., Sri Ganganagar, Rajasthan (India)

Abstract:

Introduction: the paranasal sinuses are mucosa-lined structures physically contiguous with the nasal cavity that aid in insulation, reducing cranial weight, heating & humidifying the air, imparting resonance to the voice, providing airway defense and simply to replace functionless bone. Sinusitis is rarely life threatening, but the complex anatomy of the facial planes, the associated venous and lymphatic spread and the close location to the central nervous system can lead on to serious complications. It is, therefore, important to understand the normal anatomy of the paranasal sinuses in order to understand the pathogenesis of sinus disease. Hence, the aim of the present study was deciphering the role of ct as the investigation of choice for the preoperative evaluation of the nose & paranasal sinuses and for delineation of obstructive inflammatory sinus disease to aid in the diagnosis and management of recurrent & chronic disease and to define the bony anatomy before surgery.

Materials and methods: prospective cross-sectional study was conducted on 100 asymptomatic patients who were getting investigated by computed tomography for non-sinus indications in whom the paranasal sinus region could be included in the field of study referred to department of radio-diagnosis and imaging from indoor and outdoor departments of jan sewa hospital of dr. S. S. Tantia medical college, sri ganganagar.

Results: the majority of patients were in the age group of 21-40 years (42.3%) with 70% being male. Patients in the age group equaling or more than 61 years & with diabetes had the most number of incidental findings (68.2%) agger nasi was the commonest anatomical paranasal sinus variant (82.9%) followed by concha bullosa (39.3%), deviation of the nasal septum (35.4%), onodi cells (12.2%) & haller cells (11.8%). Incidental paranasal sinus abnormality in the form of mucosal thickening, sinus secretions or polyps were detected in 51.9% patients, mucosal thickening being most common (40.1%) followed by secretions (31.9%) and mucosal polyps (3.0%). Incidental paranasal abnormalities were most commonly noted in the ethmoid sinuses (36.7%) followed by the maxillary sinuses, sphenoid sinuses and then frontal sinuses in descending order of involvement.

Conclusion: computed tomography (ct) provides a "road map" for diagnosis and management of recurrent & chronic paranasal sinus disease and to delineate the bony anatomy before sinus surgery and to get an insight into anatomical variants apropos of their clinical relevance & impact on sinus disease.

Key-words: Para-nasal sinuses (PNS), computed tomography (CT), enigma, anatomical variants

Date of Submission: 01-11-2024

Date of Acceptance: 11-11-2024

I. Introduction:

The paranasal sinuses are mucosa-lined structures physically contiguous with the nasal cavity. They were first described by Leonardo da Vinci in the publication "Two Views of the Skull." Since his description, numerous theories have been espoused on the anatomical or physiologic importance of the sinuses in humans. These include insulation, reducing cranial weight, heating and humidifying the air, imparting resonance to the voice, providing airway defense and simply to replace functionless bone. Despite the proliferation of theories, their functional role remains an enigma, even prompting some authors to argue that they have proved much more of a liability than an asset. ^[11] However, sinusitis continues to be one of the most prevalent disorders encountered in general medicine practice ^[2] as well as in the otorhinololaryngology department.

Sinusitis is rarely life threatening, but the complex anatomy of the facial planes, the associated venous and lymphatic spread and the close location to the central nervous system can lead on to serious complications. It is, therefore, important to understand the normal anatomy of the paranasal sinuses in order to understand the pathogenesis of sinus disease. There are four pairs of sinuses named for the bones of the skull they pneumatize. They are the maxillary, ethmoid, frontal, and sphenoid sinus. The osteomeatal complex encompasses the frontal

recess, ethmoid infundibulum, hiatus semilunaris and middle meatus. It constitutes the common drainage pathway of the frontal, maxillary, and anterior ethmoid air cells and patency of the osteomeatal complex is critical for normal sinus drainage and ventilation.^[3] Numerous pathological processes including allergy, viral infections and pollutants cause sinonasal mucosal inflammation leading to occlusion of the ostiomeatal complex. ^[4] Mucosal swelling impairs mucociliary clearance and results in sinus ostia obstruction. Sinus excretions then pool and thicken, creating a nidus for superinfection.

Conventional radiography has been mostly superceded by CT as the investigation of choice for evaluation of the paranasal sinuses. Hence, the aim of the present study was deciphering the role of CT as the investigation of choice for the preoperative evaluation of the nose & paranasal sinuses and for delineation of obstructive inflammatory sinus disease. ^[5] The primary role of CT is to aid in the diagnosis and management of recurrent and chronic disease and to define the bony anatomy before surgery. Sinus disease usually manifests with air–fluid levels, mucosal thickening or opacification of the normally aerated sinus lumen. Acute sinusitis may present with isolated air fluid level while presence of sclerotic, thickened sinus wall supports a diagnosis of chronic sinusitis ^[6]

Anatomical variants in the para nasal sinus region are another area where there is still a lack of consensus among clinicians as regards to their clinical relevance and impact on sinus disease. The variants commonly seen include agger nasi, concha bullosa, haller cells, paradoxical middle turbinate, and onodi cells. During our study we came across all of these variants as well as some rarer ones including vomeral pneumatisation and turbinate sinus.

In this study, we evaluated the CT findings in the paranasal sinus region in 100 patients who presented for non-sinus related indications. A significant percentage of these asymptomatic patients were noted to have incidental sinus abnormalities. A statistical comparison was done comparing our study with similar studies done in various other countries. We also noted prevalence of various anatomical variants and tried to find an association between incidental sinus abnormalities and presence of anatomical variants.

II. Aims And Objectives

- □ To decipher the role of CT as the investigation of choice for the preoperative evaluation of the nose & paranasal sinuses
- □ To delineate causes of obstructive inflammatory sinus disease to aid in the diagnosis and management of recurrent and chronic diseases
- □ To study the prevalence of various paranasal anatomical variants and find an association between incidental sinus abnormalities and presence of anatomical variants

III. Materials And Methods

Prospective cross-sectional study was conducted on 100 asymptomatic patients who were getting investigated by computed tomography for non-sinus indications in whom the paranasal sinus region could be included in the field of study referred to Department of Radio-Diagnosis and Imaging from indoor and outdoor departments of Jan Sewa Hospital of Dr. S. S. Tantia Medical College, Sri Ganganagar. An exclusion criteria was maintained to ensure that these patients did not have any symptoms of sinus disease or any relevant history suggestive of predisposition to sinus disease.

Patients who had a history of any of the following symptoms were excluded from the asymptomatic group - 1. Recurrent or chronic headache 2. Facial pain 3.Nasal drainage (anterior rhinorrhea or post nasal drip) 4.Nasal congestion 5.Dysosmia 6. Chronic low grade fever. We also excluded all patients who were being investigated for trauma, patients who gave history of recent or old trauma near the region of the paranasal sinuses and also all patients in altered sensorium who were unable to provide a reliable history for the symptoms mentioned above.

All the scans were done on the GE SPIRAL (HELICAL) HISPEED & HITACHI SUPRIA MULTI-SLICE CT scanner in Department of Radio-Diagnosis and Imaging of our hospital. The results of study were systematically collected, assimilated and analyzed to draw valid conclusions.

IV. Results & Discussion

The present study "DECIPHERING THE ENIGMA OF NASAL & PARANASAL ANATOMY THROUGH COMPUTED TOMOGRAPHY (CT) IMAGING" was conducted on 100 asymptomatic patients who got investigated by computed tomography for non-sinus indications in whom the paranasal sinus region could be included in the field of study, referred to Department of Radio-Diagnosis and Imaging from indoor and outdoor departments of Jan Sewa Hospital of Dr. S. S. Tantia Medical College, Sri Ganganagar. The results were tabulated & categorically arranged and statistical analysis was carried out. The majority of patients were in the age group of 21-40 years (42.3%) with 70% being male. Patients in the age group equaling or more than 61 years & with diabetes mellitus had the most number of incidental findings (77%)

Agger nasi was the commonest anatomical paranasal sinus variant (82.9 %) followed by concha bullosa (39.3 %), deviation of the nasal septum (35.4 %), Onodi cells (12.2 %) & Haller cells (11.8 %) ethmoid bulla (4.4 %), paradoxical middle turbinate (3.9 %), pneumatisation of the vomeral bone (1.3 %), hypertrophy of inferior turbinate (1.3 %), hypoplastic frontal sinus (0.4 %) and sinus turbinate (0.4 %). These findings very well corresponds to the previous studies done by Maru and Gupta^[7] who observed agger nasi in 88.5% of their study population, Nitinavankarn et al^[8] reporting concha bullosa as being present in 34.1 % of the study group, Dua et al^[9] in their study on chronic sinusitis, reporting DNS present in 44 % of the patients and Jones et al^[10] who observed Haller cells and Onodi cells in approximately 12 % of their study population.

Incidental paranasal sinus abnormality in the form of mucosal thickening, sinus secretions or polyps were detected in 51.9 % patients, This was higher than Lloyd et al ^[11] who had found incidental sinus findings in 30 % of the study group or Havaz et al ^[12] who observed them in 42.5 % of their study group.

Mucosal thickening was the most common abnormal pattern seen in the patients who had incidental findings in the paranasal sinuses in this study (36.5 %). Havaz et al ^[12] had also reported mucosal thickening to be the most common incidental finding in the paranasal sinuses.

Sinus secretions were identified in 21.4 % subjects followed by mucosal polyps in 3 % subjects. This was lower than Havaz et al ^[12] who had reported polyps in 7.4 % of their study group.

In our study, 71.4 % patients had polyps involving the maxillary sinuses followed by the involvement of ethmoid and sphenoid sinus. This distribution pattern closely correlates with the study done by Havaz et al ^[12] who had reported 79.6 % of the incidental polyps in his study as being present in the maxillary sinus.

In terms of distribution, the ethmoid sinuses were found to be the most commonly affected among the patients who demonstrated mucosal thickening or secretions. This pattern corresponded to both Havaz et al ^[12] and Lloyd et al ^[11] The ethmoid sinuses were found to be involved in 43.5 % patients followed by maxillary sinuses (26.4 %), sphenoid sinuses (23.3 %) and frontal sinuses (6.8 %). The distribution as reported by Havaz et al ^[12] was ethmoid sinuses (28.4 %), maxillary sinuses (24.8 %), sphenoid sinuses (9.5 %) and frontal sinuses (4.6 %) in descending order of involvement. Maxillary and ethmoid sinuses were the two most commonly affected sinuses and between them accounted for 72.2 % of the abnormal sinuses in the study.

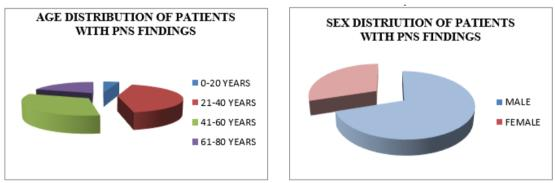

Bar Diagrams Showing Age Distribution And Sex Distribution Of Patients With Paranasal Sinus Findings

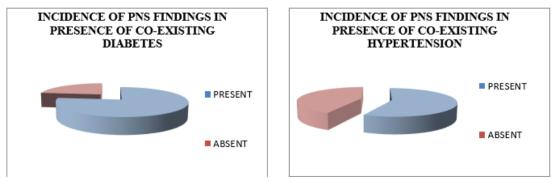

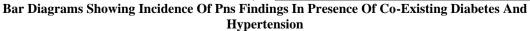

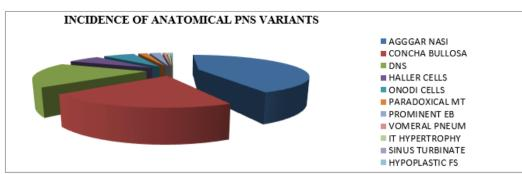

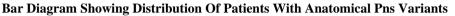

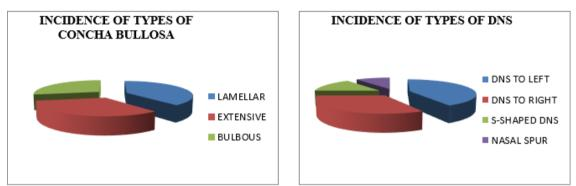

Bar Diagrams Showing Distribution Of Patients With Types Of Concha Bullosa And Dns

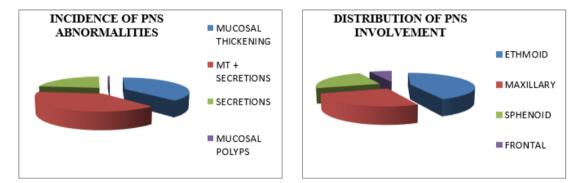

BAR DIAGRAMS SHOWING INCIDENCE OF PNS ABNORMALITIES AND PNS INVOLVEMENT



BAR DIAGRAMS SHOWING DENSITY OF PNS SECRETIONS AND DISTRIBUTION OF SINO-NASAL POLYPOSIS

DOI: 10.9790/2402-1811014348

"Deciphering The Enigma Of Nasal & Paranasal Anatomy Through Computed Tomography......

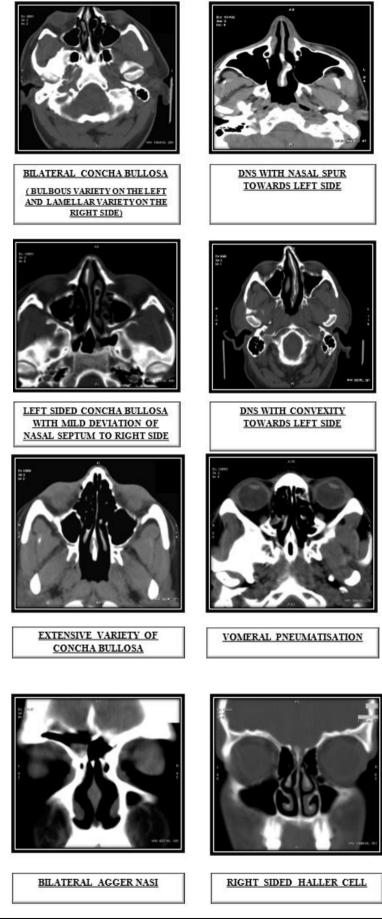

"Deciphering The Enigma Of Nasal & Paranasal Anatomy Through Computed Tomography......

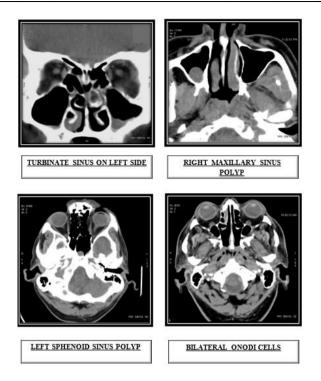

The results obtained in our study on paranasal sinus findings on CT in asymptomatic population were statistically similar to the results in comparable studies which had been conducted in other countries.

V. Conclusion

Computed tomography (CT) provides a "road map" for diagnosis and management of recurrent and chronic paranasal sinus disease and to delineate the bony anatomy before sinus surgery and to get an insight into anatomical variants apropos of their clinical relevance & impact on sinus disease, thereby aiding early diagnosis & prompt management with subsequent decrease in human morbidity and mortality.

References

- Evans Phr. The Paranasal Sinuses And Other Enigmas: An Aquatic Evolutionary Theory. J Laryngol Otol 1992; 106: 214-225
- [2] Reuler Jb, Lucas Lm, Kumar Kl. Sinusitis: A Review For Generalists. West J Med 1995; 163: 40-48
- [3] Gotwald Tf, Zinreich Sj, Corl F, Fishman Ek. Three-Dimensional Volumetric Display Of The Nasal Ostiomeatal Channels And Paranasal Sinuses. Am J Roentgenol 2001; 176 : 241–245
- [4] Yonkers Aj. Sinusitis–Inspecting The Causes And Treatment. Ear Nose Throat J 1992; 71: 258
- [5] Duvoisin B, Landry M, Chapuis L, Krayenbuhl M, Schnyder P. Low-Dose Ct And Inflammatory Disease Of The Paranasal Sinuses. Neuroradiology 1991; 33:403–406
- [6] Momeni Ak, Roberts Cc, Chew Fs. Imaging Of Chronic And Exotic Sinonasal Disease: Review. Am J Roentgenol 2007; 189: 35-45
- [7] Maru Yk, Gupta V. Anatomical Variations Of The Bone In Sinonasal Ct. Indian J Otolaryngol Head Neck Surg 2001; 53: 123-128
- [8] Nitinavakarn B, Thanaviratananich S, Sangslip N. Anatomical Variations Of The Lateral Nasal Wall And Paranasal Sinuses: A Ct Study For Endoscopic Sinus Surgery In Thai Patients. J Med Assoc Thai 2005; 88: 763 – 768
- [9] Dua K, Chopra H, Khurana As, Munjal M. Ct Scan Variations In Chronic Sinusitis. Indian J Radiol Imaging 2005; 15 (3): 315 -320
- [10] Jones Ns, Strobl A, Holland I. Ct Findings In 100 Patients With Rhinosinusitis And 100 Controls. Clin Otolaryngol 1997; 22:47-51
- [11] Lloyd Gs, Lund Vj, Scadding Gk. Ct Of The Paranasal Sinuses And Functional Endoscopic Sinus Surgery : A Critical Analysis Of 100 Asymptomatic Patients. J Laryngol Otol 1991; 105 : 181 – 185
- [12] Havas Te, Motbey Ja, Gullane Pj. Prevalence Of Incidental Abnormalities On Computed Tomographic Scans Of The Paranasal Sinuses. Arch Otolaryngol Head Neck Surg 1988; 114: 856-859.
- [13] Earwaker J. Anatomic Variants In Sinonasal Ct. Radiographics 1993; 13: 381 415
- [14] Kayalioglu G, Oyar O, Govsa F. Nasal Cavity And Paranasal Sinus Bony Variations : A Computed Tomography Study. Rhinology 2000; 38 : 108 – 113
- [15] Perez Pinas I, Sabate J, Carmona A, Catalina Herrera Cj, Jimenez Castellanos J. Anatomical Variations In The Human Paranasal Sinus Region Studied By Ct. J Anat 2000; 197: 221 – 227
- [16] Calhoun Kh, Waggenspack Ga, Simpson Cb, Hokanson Ja, Bailey Bj. Ct Evaluation Of The Paranasal Sinuses In Symptomatic And Asymptomatic Population. Otolaryngol Head Neck Surg 1991; 104: 480 – 483
- [17] Rao Vm, El Noueam Ki. Sinonasal Imaging: Anatomy And Pathology. Radiol Clin North Am 1998; 36: 139-41
- [18] Zinreich Sj. Paranasal Sinus Imaging. Otolaryngol Head Neck Surg 1990; 103: 863-869.