Micro architecture of the Testes following administration of Coconut Oil (Cocos nucifera L.) on Adult

Albino Wistar Rats

Victor A. Fischer, Christabel Francis, Christie E. Fischer Department of Anatomical Sciences, Faculty of Basic Medical Sciences, University of Calabar, Calabar, Nigeria. Corresponding Author: Christie E. Fischer

Abstract: This study was aimed at determining the effect of different dosages of coconut oil on the histology of the testis. The rats in the control group were administered with distilled water while those in the low, moderate and high dose groups were administered with coconut oil extract of 0.5, 1.1 and 2.2ml/kg body weight respectively once daily for fourteen days. On day 14 of the experiment, the rats were sacrificed. The testes of rats from various groups were carefully dissected out and weighed. There was no significant decrease (p<0.05)in mean testicular weight of the treated rats; low dose (1.14 ± 0.05) , moderate dose (1.16 ± 0.05) and high dose (1.12 ± 0.06) groups compared to the control rats (1.20 ± 0.04) . The histological sections revealed proliferation of seminiferous epithelium especially that of the high dose group. In conclusion, coconut oil has no deleterious effect on the histology of the testes and could lead to increased spermatogenesis.

Keywords: Cocos nucifera, testis, histology, spermatogenesis

Date of Submission: 28-07-2019

Date of Acceptance: 13-08-2019 _____

I. Introduction

Coconut (Cocos nucifera) is consumed locally as food, while its oil (coconut oil) is used for cooking, soap making and production of margarine (Ishiaq & Odeyemi, 2012). Coconut oil is extracted using heat, pressure and/or chemical solvents (Ishaq & Odeyemi, 2012). In recent years, this oil has attained superstardom in the healthy foods' world. Many people are adopting its use, nutritionists advocating it and patients acclaiming its many virtues and as such, a number of health benefits have been attributed to this oil. Coconut oil consists of a mixture of triglycerides containing only short and medium chain saturated fatty acids (92%) i.e. healthy fats and unsaturated fatty acids (8%) (Dayrit, 2003). One tablespoon of coconut oil contains 14 grams of total fat, 12 grams of which are saturated fat. This means that about 86% of the total fat content of coconut oil comes from saturated fat (USDA, 2017). Medium chain triglycerides taken at fairly high doses reduce blood cholesterol levels and coconut oil is nature's richest source of medium chain triglycerides (Calbom and Calbom, 2005). When it comes to cooking, refined coconut oil has an advantage over most other oils because it can be heated to higher temperatures (up to 450°F) without becoming damaged (Srivastava et al., 2010; Fullana, Carbonell-Barrachina and Sidhu, 2004). Coconut oil is beneficial in different ways to man. The oil plays a great role in skin care, hair care, stress relief, weight loss and cholesterol level maintenance, immunomodulatory effects, cardiovascular uses and more recently in Alzheimer's disease. Other potential benefits include prevention of different biological conditions due to its active polyphenol components (Nevin & Rajamohan, 2004). Coconut oil is a good source of iron, sodium, potassium and calcium because the concentrations of these elements in the oil meet up with the adequate quantity needed by the body daily. Thus, coconut oil has both nutritional and pharmacological benefits and being free from lead, it is safe for human consumption (Sani et al., 2014). Research has shown that coconut oil raises the level of total and Low Density Lipoprotein (LDL) cholesterol in the blood more than a diet with unsaturated plant oils like safflower oil (Cox et al., 1994). However, some studies have shown that consuming coconut oil is associated with an increase in High Density Lipoprotein (HDL) - good cholesterol (Feranil et al., 2011; Voon et al., 2011).

Over the years, infertility has been on the increase in both males and females. The increase in male infertility however has become a source of global concern. This has been attributed to factors such as smoking, drinking of alcoholic beverages and use of restricted drugs, stress, poor nutrition and lack of exercise (Berkley, 2004). Also, injury to the testes, blockage in the vas deferens, excessive heat to the testes, vitamin deficiencies and varicocoele have also been associated with infertility in men (Swierzewski, 2009). With the upsurge of the use of coconut oil as a pro-fertility agent to alleviate the problem of infertility, there is need to know the side effects excessive intake could play out. It is known that the fatty acid composition of sperm membranes, especially their unsaturated components, determine their biophysical characteristics such as fluidity and flexibility as appropriate for their specific functions including sperm motility and fertilizing capacity (Khatibjoo *et al.*, 2011). Adding some quantity of corn oil, coconut oil, groundnut oil and palm oil etc. to your meal may improve semen quality of any animal, mammal as well as human (Naji, 2013) but consuming high rates of these fatty diets induce systematic metabolic changes in blood plasma, liver and urine samples involving several metabolic pathways (An *et al.*, 2013). Diets combining high fat and cholesterol can also produce changes in lipid composition and enzyme metabolism (Quiles & Ramirez-Tortosa, 2008). Due to the abundance of coconuts in the Southern part of Nigeria (Odenigbo & Otisi, 2011) and considering its high demand especially for the extraction of coconut oil, the present study was carried out to examine the effect of coconut oil on the histology of the testes using Albino Wistar rats.

II. Materials and method

Twenty adult male albino Wistar rats was used for the study. These rats were acquired from University of Calabar Animal Farm. The rats were put into four well ventilated cages which were obtained from the Faculty of Basic Medical Sciences' Animal House, University of Calabar. The rats were fed using Grower's Feed (obtained from Vital Feeds) and distilled water. They were maintained under standard conditions with a temperature range of 25-27°C under day/night 12-12hr photoperiodicity. The control group was treated orally with diet and distilled water while the experimental groups were treated orally with diet, water and coconut oil.

Coconut oil extraction

Sixteen mature coconuts were obtained from the market. The coconut oil was extracted using a modified wet extraction method described by nevin and Rajamohan (2004, 2006). The solid endosperm of mature coconuts were crushed and made into viscous slurry. About 500ml of warm water was added to the slurry obtained and squeezed through a fine sieve to obtain coconut milk. The resultant coconut milk was left for 24hrs to facilitate the gravitational separation of the emulsion as described by Onsaard *et al.* (2005) and Nour *et al.* (2009). Demulsification produced layers of an aqueous phase (water) on the bottom, an emulsion phase (cream) in the middle layer and an oil phase on top as described by Nour *et al.* (2009). The oil on top was scooped and heated for about 4hrs to remove moisture. The obtained virgin coconut oil (VCO) was then filtered through a fine sieve, stored at room temperature and used for the experiment.

Experimental design

The twenty adult male albino Wistar rats were divided into control and experimental groups. The experimental group was further divided into three groups; low, moderate and high dose with five animals in each. The control group received normal saline and experimental groups; Low Dose (LD), Moderate Dose (MD) and High Dose (HD) received coconut oil extract of 0.5ml/kg b.w, 1.1ml/kg b.w and 2.2ml/kg b.w respectively for fourteen days via orogastric tube. After 14 days, the animals were sacrificed and testes collected for histopathological studies

Statistical analysis

All data obtained from the analysis were normally distributed. The differences between the treated and control groups were statistically evaluated using a ANOVA and SPSS Computer Package since the data were parametric. All data will be expressed as mean values \pm SEM with significant values at p<0.05.

III. Results

This analysis was carried out using the testes of 20 adult male albino Wistar rats that were divided into four groups (n=5/group) thus: Control rats which received distilled water, Low dose (LD) rats which received 0.5ml/kg body weight, Moderate dose (MD) rats which received 1.1ml/kg body weight and High dose (HD) rats which received 2.2ml/kg body weight of oil.

Testicular Weights

In this present study, coconut oil caused significant decrease (p<0.05) in the testicular weight of treated rats; low dose (1.14 ± 0.05), moderate dose (1.16 ± 0.05) and high dose (1.12 ± 0.06) groups compared to the control rats (1.20 ± 0.04). The moderate dose group presented a significantly higher (p<0.05) value compared to the low dose and the high dose groups. (Table 1)

Histological Sections

Histological sections of control rats showed normal histo-architecture of seminiferous tubule, spermatocyte, lumen, basement membrane, spermatogonium, Leydig cell, Sertoli cell, spermatids (Plate 1). Sections of testes of Low dose rats treated with coconut oil at dose level of 0.5ml/kg body weight and Moderate dose rats treated with coconut oil at dose level of 1.1ml/kg body weight showed normal histo-architecture as

seen in the control with proliferating spermatogonia at different stages of maturation (Plates 2 & 3). While High Dose rats treated with coconut oil at dose level of 2.2ml/kg body weight revealed proliferation of spermatocytes and increased spermatogenesis (Plate 4).

Experimental Groups	Testicular weight (g)	
Control	1.20 ± 0.04	
Low dose	$1.14{\pm}0.05$	
Moderate dose	1.16±0.05	
High dose	1.12±0.06	

Table 1: Comparison of testicular weights between the control and experimental groups

TESTICULAR WEIGHT						
1.2 - 1.18 - 1.16 - 1.14 - 1.12 - 1.1 •						
1.08 +	CONTROL		MODERATE	HIGH DOSE		
DOSE Experimental Groups						

Values are expressed as mean±SEM, n=5

FIG 1: Chart showing testicular weights in the different experimental groups

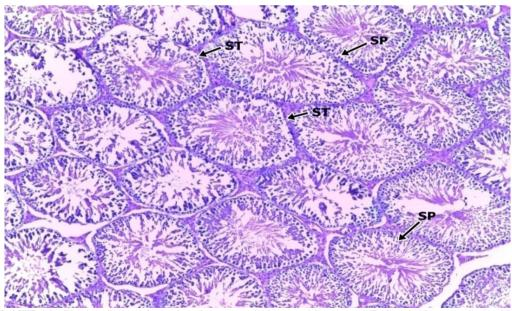

PLATE 1A: Testis of control rat showing normal histo-architecture. ST- Seminiferous tubule, SP-Spermatocyte H&E x100

Micro architecture of the Testes following administration of Coconut Oil (Cocos nucifera L.) on Adult

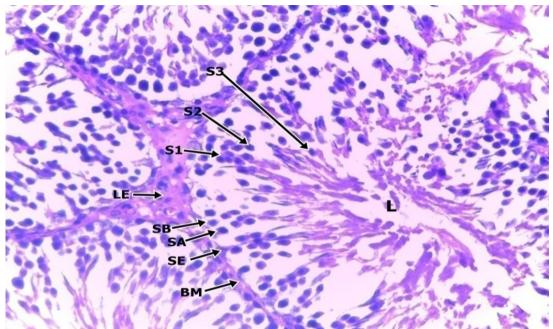

PLATE 1B: Control rat showing normal histo-architecture. L- Lumen, BM- Basement Membrane, SA-Spermatogonium A, SB- Spermatogonium B, LE- Leydig cell, SE- Sertoli cell, S- Spermatid H&E x400.

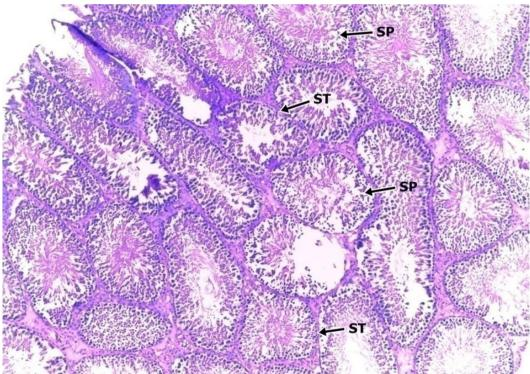

PLATE 2A: Testis of Low dose rat treated with coconut oil at dose level of 0.5ml/kg body weight showing normal histo-architecture. SP- Spermatocyte, ST-Seminiferous Tubule H&E x100

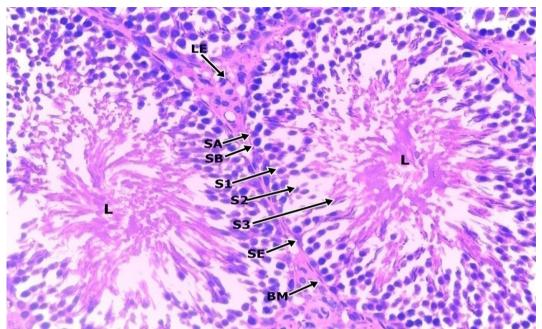

PLATE 2B: Testis of Low dose rat at dose level of 0.5ml/kg body weight showing proliferating spermatogonia at different stages of maturation. H&E x400

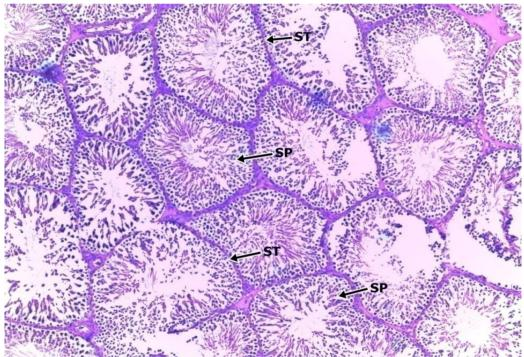

PLATE 3A: Testis of Moderate dose rat treated with coconut oil at dose level of 1.1ml/kg body weight showing normal histo-architecture. H&E x100

Micro architecture of the Testes following administration of Coconut Oil (Cocos nucifera L.) on Adult

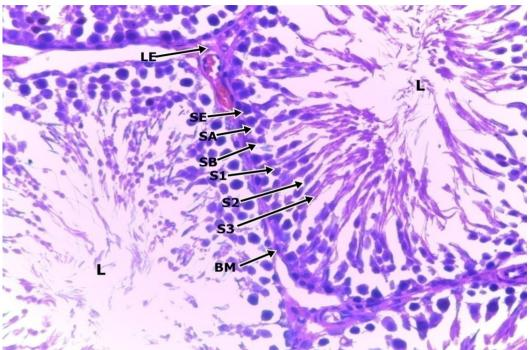

PLATE 3B: Testis of Moderate dose rat treated with coconut oil at dose level of 1.1ml/kg body weight showing spermatogenesis. H&E x400

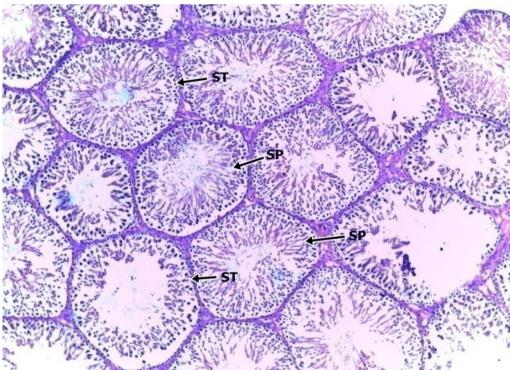

PLATE 4A: Testis of High Dose rat treated with coconut oil at dose level of 2.2ml/kg body weight showing enormous proliferation of spermatocytes. H&E x100

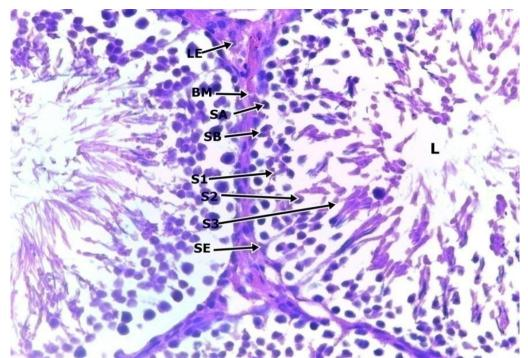

PLATE 4B: Testis of High Dose rat treated with coconut oil at dose level of 2.2ml/kg body weight showing increased spermatogenesis. H&E x400

IV. Discussion

Results from this study revealed no significant difference in mean testicular weight between the control and coconut oil-treated rats, a decrease in the mean testicular weight of the treated rats was however observed. Maina et al. (2008) reported that an increase or decrease in relative or absolute weight of an organ after administering a chemical or drug is an indication of the toxic effect of that chemical. Research has shown that blockage of the efferent ducts by cells sloughed from the germinal epithelium or the efferent ducts themselves can lead to an increase in testis weight due to fluid accumulation (Hess et al., 1991; Nakai et al., 1993), an effect that could offset the effect of depletion of the germinal epithelium on testicular weight. Also, the weight of male reproductive organs usually provides a useful reproductive risk assessment in experimental studies (Raji et al., 2005) and testicular size is the best primary assessment for spermatogenesis, since the tubules and germinal elements account for approximately 98% of the testicular mass (Sherines and Howards, 1978). The histological analysis revealed increased spermatogenesis in treated group that received oral administration of coconut oil compared to the control. There was no adverse histological change; rather there was marked proliferation of spermatogenic cell lines, transformation from primodial cells to spermatids and further to spermatozoa. The seminiferous tubules were moderately enlarged as well as the central lumen. Brucefife (2000) reported that coconut oil has an antioxidant effect. Testicular membranes are rich in fatty acids (lipid) which are prone to oxidative injury, it is reasonable to consider that lipid peroxidation (damage to cell membrane) may contribute to gonadal dysfunction (Emanuele and Emanuele, 2001). Testicular cell membrane is stabilized by vitamin (A) which is responsible for reducing lipid peroxidation (Emanuele and Emanuele, 2001).

V. Conclusion

Coconut oil has no deleterious effect on the histology of the testes and could lead to increased spermatogenesis

References

- [1]. Ahmed, M., Al-Daghri, N., Alokail, S., and Hussain, T. (2013). Potential Changes in Rat Spermatogenesis and Sperm Parameters after Inhalation of *Boswellia papyrifera* and *Boswellia carterii* Incense. *Int. J. Environ. Res. Public Health* 2013, *10*, 830-844; doi:10.3390
- [2]. Ali, M. (2007). The effect of alcoholic extract of coconut (Cocos nucifera L.) fruits on some reproductive aspects of male albino mice. Ph.D Thesis. Department of Physiology. University of Basrah.

- [5]. Bruce, C. N. (2004). The Coconut Oil Miracle. Harper & Row Avery, USA.
- [6]. Brucefife, N. D. (2000). The Miracles of Coconut oil. Health Wise Publications, Piccadilly Books, Limited.
- [7]. Calbom, C., & Calbom, J. (2005). The Coconut Diet. Warner Books, USA. pp. 7-47.

DOI: 10.9790/3008-1404030109

^{[3].} Arunima, S. & Rajamohan, T. (2013). Effect of virgin coconut oil enriched diet on the antioxidant status and paraoxonase 1 activity in ameliorating the oxidative stress in rats - a comparative study. *Food Func.*, 4, 9:1402-9.

 ^{[4].} Benninghoff, A. (1993). Testis, epididymis and spermatogenesis: History. Retrieved from <u>http://www.urology-textbook.com/testis-histology.html</u>

- [8]. Chandra, S. (2017). The Best Cooking Oils for Your Health. Retrieved from <u>http://food.ndtv.com/food-drinks/the-best-cooking-oils-for-your-health-694363</u>
- [9]. Cox, C., Mann, J., Chisholm, A. and Sutherland, W. (1994). "Effects of coconut oil, butter and safflower oil on lipids and lipoproteins in persons with moderately elevated cholesterol levels." *Atherosclerosis*. 109(1–2):146–147. doi:10.1016/0021-9150(94)93598-x.
- [10]. Dayrit, C. S. (2003). Cococnut oil: Atherogenic or Not? (What therefore causes Atherosclerosis?), Philippine Journal of Cardiology, 31(3): 97-104.
- [11]. Dayrit, C. S. (2004). Coconut oil in health and disease: Its Monolaurins potential as cure for HIV/AIDS. National Academy of Science and Technology, Philippines.
- [12]. De Lourdes, A. M., Molina, V., Más, R., Carbajal, D., Marrero, D., Gonzalez, V., Rodriguez, E. (2007). Effects of coconut oil on testosterone-induced prostatic hyperplasia in Sprague-Dawley rats. *The Journal of Pharmacy and Pharmacology*, 59(7): 995-999.
 [12] D. B. J. D. G. (2000). State of the s
- [13]. DeRooij, D. G. (1998). Stem cells in the testis. Int. J. Exp. pathol. 79: 67-80.
- [14]. Deweck, A. C. (1996). Article for cosmetics and Toiletries magazine ethnobotanical plants from Africa. Part two, Research Director, Peter Black, Medicare Ltd. white horse Business Park , Aintree Avenue , Wiltswshire , Uk BA 140XB.
- [15]. Dohle, G., Weidner, W., Jungwirth, A., Colpi, G., Papp, G., Hargreave, T. (2004). EAU, Guidelines on male infertility *European* Urology 48 (5): 703-711.
- [16]. Dosumu, O. O., Duru, F. I. O., Osinubi, A. A., Oremosu, A. A., Noronha, C. C. (2010). Influence of virgin coconut oil (VCNO) on oxidative stress, serum testosterone and gonadotropic hormones (FSH, LH) in chronic ethanol ingestion. Agriculture and Biology Journal of North America, 1(6): 1126-1132. doi:10.5251/abjna.2010.1.6.1126.1132.
- [17]. Emanuele, M. A. and Emanuele, A. (2001). Alcohol and the male reproductive system. Alcohol Research and Health, 25:4.
- [18]. Enig, M. G. (1997). Coconut oil: An Anti-bacterial, Anti-viral Ingredient for food, Nutrition and health. AVOC Lauric Symposium. Manila, Philippines oct. 17.
- [19]. Evangelista, M. T., Abad-Casintahan, F. & Lopez-Villafuerte, L. (2014). The Effect of topical virgin coconut oil on SCORAD index, trans epidermal water loss, and skin capacitance in mild to moderate pediatric atopic dermatitis: a randomized, double-blind, clinical trial. *Int J. Dermatol*; 53, 1:100-8.
- [20]. Feranil, A. B., Duazo, P. L., Kuzawa, C. W. and Adair, L. S. (2011). "Coconut oil is associated with a beneficial lipid profile in pre-menopausal women in the Philippines." Asia Pacific Journal of Clinical Nutrition. 20(2):190–195.
- [21]. Fife, B. (2005) Coconut cures: Preventing and treating common health problems with coconut. Piccadilly Books, Ltd., London, 184-185.
- [22]. Fullana, A., Carbonell-Barrachina A. A., and Sidhu, S. (2004). "Comparison of Volatile Aldehydes Present in the Cooking Fumes of Extra Virgin Olive, Olive, and Canola Oils." J Agric Food Chem. 52(16):5207–5214. doi:10.1021/jf035241f.
- [23]. Gans, W., & Kauwell, G., (2017). Coconut Oil: A Healthy Heart Fat? FSHN17-1 http://edis.ifas.ufl.edu.
- [24]. Ghadiri, M. K. and Gorji, A. (2004). Natural remedies for importance in medieval Persia, International Journal of Importance Research, The Journal of sexual medicine, 16:80- 83.
- [25]. Ghazali, H. M., Tan, A., Abdulkarim, S. M., Dzulkifly, M. H. (2009). Oxidative stability of virgin coconut oil compared with RBD palm olein in deep-fat frying of fish crackers. *Journal of Food and Environment*, 7(3-4): 23-27.
- [26]. Hess, M. (2002). The Effects of prostagloandin F2 oxytocin and gonadotropin releasing hormone on ejaculate characteristics in the dog. Blacks burg, Virginia Polytechnic Institute and State University.
- [27]. Hess, R. A., Moore, B. J., Forrer, J., Linder, R. E., and Abuel-Atta, A. A. (1991). The fungicide benomyl (m e t h y l 1 (b u t y l c a r b a m o y l) 2 benzimidazolecarbamate) causes testicular dysfunction by inducing the sloughing of germ cells and occlusion of efferent ductules. Fundam. Appl. Toxicol., 17: 733-745.
- [28]. Ishiaq, O., Odeyemi, F., (2012). Bio-nutritional constituents of coconut fruit and its possible medicinal applications. African Journal of Plant Science Vol. 6(12), pp. 309-313. <u>http://www.academicjournals.org/AJPS.</u>
- [29]. Kabara, J. J. (2000). Health oils from the Tree of Life: Nutritional and health aspects of coconut oil. Indian Coconut J. 31(8): 2-8.
- [30]. Karen, A. T., Gendt, K. D., Atanassova, N., Walker, M., Sharpe, R. M., Sounders. P. T. K., Denolet, E. and Verhoeven, G. (2004). The role of androgens in Sertoli cell proliferation and functional maturatrion: studies in mice with total or Sertoli cell- selective ablation of the androgen receptor. Endocrinology, 146:2674-2683.
- [31]. Katz, D. F. and Yanagimachi, R. (1980). Movement characteristics of hamster spermatozoa within the oviduct. Biol. Reprod. 22:759-764 [Abstract].
- [32]. Kappally, S., Shirwaikar, A. & Shirwaikar, A. (2015). Coconut oil a review of potential applications. *Hygeia.J.D.Med.*, 3(1): 23 35DOI:10.15254/H.J.D.Med.7.2015.149.
- [33]. Kayode, O., Olusegun, J., Adesanya, A., Idowu, O., Josiah, S., Tolupe, O. (2007). Effects of crude ethanolic extract of *Garcinia cambogia* on the reproductive system of male wistar rats (*Rattus novergicus*). *African Journal of Biotechnology*. 6(10); 1236-1238.
 [34]. Kerr, J. B. (1992). Functional cytology of the human testis. Bailieres . Clin .Endocrinol . Metab . 6 : 235-250.
- [34]. Kerr, J. B. (1992). Functional cytology of the human testis. Bailieres . Clin .Endocrinol . Metab . 6 : 235-250.
 [35]. Kerr, J. B. and deKretser, D. (1989). The cytology of human testis. In Burger, M.D.; deKretser, D.eds. The testis. New York; Raven Press: 141-169.
- [36]. Khatibjoo, A., Kermanshahi, H., Alimon, R., Golian, A. & Zaghari, M. (2011). Effect of Omega 6: Omega 3 Fatty Acid Ratios on Semen Quality of Malaysian Village Roosters. *Global Veterinaria* 6 (2), 213-219.
- [37]. Luna, L. G. (1993). Manual of histology staining methods of armed forces institute of pathology. 4th ed. Lange Medical printer. UK; p: 65-78.
- [38]. Maina, M. B., Garba, S. H., & Jacks, T. W. (2008). Histological evaluation of the rats testis following administration of a herbal tea mixture. J. Pharmacol. Toxicol., 3: 464-470.
- [39]. Naji, N. S. (2013). The effect of corn oil in sperm parameters and levels of some hormone, elements, and biochemical parameters in serum of white male rabbits. *Journal of Natural Sciences Research*, 133 143.
- [40]. Nevin, K. G., Rajamohan, T. (2004). Beneficial effects of virgin coconut oil on lipid parameters and in vitro LDL oxidation. *Clinical Biochemistry*, 37(9): 830-835.
- [41]. Nevin, K. G., Rajamohan, T. (2006). Virgin coconut oil supplemented diet increases the antioxidant status in rats. *Food Chemistry*, 99(2): 260-266.
- [42]. Nevin, K. G. & Rajamohan, T. (2010). Effect of topical application of virgin coconut oil on skin components and antioxidant status during dermal wound healing in young rats. *Skin Pharmacol Physiol*, 23, 6:290-7.
- [43]. Niknamian, S., & Niknamian, S. (2013). Dodecanoic-Acid in Extra Virgin Coconut Oil May Reduce the Incidence of Heart Disease and Cancer in Humans. International Journal of Science and Research (IJSR). Index Copernicus Value (2013): 6.14, Impact Factor (2015): 6.391.

- [44]. Nneli, R. O., Woyike, O., A. (2008). Anti-ulcerogenic effects of coconut (*Cocos nucifera*) extract in rats. Phytother. Res. 22:970-972.
- [45]. Nour, A. H., Mohammed, F. S., Yunus, R. M., Arman, A. (2009). Demulsification of virgin coconut oil by centrifugation method: A feasibility study. *International Journal of Chemical Technology*, 1(2): 59-64.
- [46]. Nurul-Iman, B. S., Kamisah, Y., Jaarin, K. & Qodriyah, H. M. S. (2013). Virgin Coconut Oil Prevents Blood Pressure Elevation and Improves Endothelial Functions in Rats Fed with Repeatedly Heated Palm Oil. *Evid Based Compl Alt Med*; 5; 2013:629329.
- [47]. O'Donnell, L., Robertoson, K. M., Jones, M. E., and Simpson, E. R. (2001). Estrogen and spermatogenesis. Endocr. Rev. 22: 289-318.
- [48]. Odenigbo, U. M., & Otisi, C. A. (2011). Fatty acids and Phytochemical content of different coconut seed flesh in Nigeria. International Journal of Plant Physiology and Biochemistry Vol. 3(11), pp. 176-182.
- [49]. Ogedengbe, O. O., Jegede, A. I., Onanuga, I. O., Offor, U., Naidu, E. C. S., Aniekan, I. P. & Azu, O. O. (2016). Coconut Oil Extract Mitigates Testicular Injury Following Adjuvant Treatment with Antiretroviral Drugs. *Toxicol. Res.* 32 (4): 317-325.
- [50]. Olayemi, F. O. (2010). A review on some causes of male infertility. African Journal of Biotechnology. Vol. 9(20), pp. 2834-2842. DOI: 10.5897/AJB09.1996
- [51]. Onsaard, E., Vittayanont, M., Srigam, S., McClements, D. J. (2005). Properties and stability of oil-in-water emulsions stabilized by coconut skim milk proteins. *Journal of Agriculture and Food Chemistry*, 53: 5747-5753.
- [52]. Pant, N., & Srivastava, S. P. (2003). Testicular and spermatotoxic effect of quinaphos in rats. J. Appl. Toxicol. 23: 271-274.
- [53]. Parvinen, M. (1982). Regulation of the seminiferous epithelium. Endocr. Rev., 3: 404 417.
- [54]. Print, C. G. and Loveland, K. L. (2000). Germ cell suicide: new insights into apoptosis during spermatogenesis bioessays. 22: 423-430.
- [55]. Quiles, J. L. & Ramirez-Tortosa, M. C. (2008). Fatty Acids and Aging. In: Chow, Ch.K., Ed., Fatty Acids in Foods and Their Implications, CRC Press, Taylor & Francis Group, New York, 955-976.
- [56]. Raji, Y., Ifabunmi, S. O., Akinsomisoye, O. S., Morakinyo, A. O., Oloyo, A. K. (2005). Gonadal responses to antipsychotic drugs: Chlorpromazine and thioridazine reversibly suppress testicular functions in albino rats. Int. J. Pharmacol. 1: 287-292.
- [57]. Radenamad, N., Vongvatcharon, U., Withyachumnarnkul, B., and Connor, J. R. (2006): Serum level of 17 Bestradiol in ovariectomized rats feed young coconut juice and its effect on wound healing songklanakarin J. SCI. Technol., 28:897-910.
- [58]. Read, J. (1999). ABC of sexual health: Sexual problems associated with infertility, pregnancy, and ageing. British Medical. Journal. 318:587-589.
- [59]. Russell, L. D., Ettin, R. A., Sinha Hikim, A. P. and Clegg, E. D. (1990). Histological and histopathology Evaluation of the testis. Clear water, F1; cache Riverpress.
- [60]. Sharpe, R. M., Mekinnell, C., Kivlin, C. and Fisher, J. S. (2003). Proliferation and functional maturation of sertoli cells, and their relevance to disorders of testis function in adulthood. Reproduction, 125: 769-784.
- [61]. Shimamoto, K. & Sofikitis, N. (1998). Effect of hypercholesterolaemia on testicular function and sperm physiology. Yonago Acta medic, 41:23–29.
- [62]. Srivastava, S. M., Singh, J., George, K., Bhui, A., Saxena, M. and Shukla, Y. (2010). "Genotoxic and carcinogenic risks associated with the dietary consumption of repeatedly heated coconut oil." *Br J Nutr.* 104(09):1343–1352. doi:10.1017/s0007114510002229.
- [63]. Thomas, M. J, Thomas, J. A. (2001). Toxic responses of the reproductive system. In: Casarett & Doull's Toxicology- The basic science of poisons (6th ed.), McGraw-Hill Medical Publishing Division, New York, pp. 677-681.
- [64]. Villarino, B. J., Dy, L. M. and Lizada, M. C. C. (2007). "Descriptive sensory evaluation of virgin coconut oil and refined, bleached and deodorized coconut oil." *LWT-Food Sci Technol*. 40(2):193–199. doi:10.1016/j.lwt.2005.11.007.
- [65]. Yeap, S. K, Beh, B., K., Ali, N. M., Yusof, H. M., Ho, W. Y. & Koh, S. P. (2015). Antistress and antioxidant effects of virgin coconut oil in vivo. *Exp Ther Med.*, 9, 1:39.

Albino Wistar Rats" Micro architecture of the Testes following administration of Coconut Oil (Cocos nucifera L.) on Adult . " IOSR Journal of Pharmacy and Biological Sciences (IOSR-JPBS) 14.4 (2019): 01-09.